CASE REPORT

Melanoma in situ mimicking a Lichen planus-like keratosis

Andrea Sisti^{1*}, Amgiad Fallaha^{2*}, Juri Tassinari¹, Giuseppe Nisi¹, Luca Grimaldi¹, Klaus Eisendle³

¹Division of Plastic and Reconstructive Surgery, Department of Medicine, Surgery and Neuroscience, S. Maria alle Scotte Hospital, University of Siena, Italy; ²Department of Dermatology, Venereology and Allergology. Academic Teaching Department of Medical University Innsbruck, Central Teaching Hospital Bolzano/Bozen, Italy; ³Klaus Eisendle, MD, Professor, College of Health Care Professions Claudiana, Böhlerstr. 13, Bolzano/Bozen, Italy

Summary. The incidence of melanoma has steadily increased over the past three decades. Melanoma in situ (MIS), defined as melanoma that is limited to the epidermis, contributes to a disproportionately high percentage of this rising incidence. Amelanotic melanoma presents as an erythematous macule or plaque and may initially be misdiagnosed as an inflammatory disorder. We report a case of amelonatic MIS raised on non-sun-exposed skin, inducing a lichen planus-like keratosis as inflammatory reaction, which clinically masked the melanoma. (www.actabiomedica.it)

Key words: dermoscopy, lichen planus-like keratosis, melanoma in situ

Introduction

The incidence of melanoma has steadily increased over the past 3 decades, being melanoma in situ (MIS) a disproportionately high percentage of the rising incidence (1-3).

The recognition of suspicious lesions even with the use of the dermatoscope sometimes becomes a real challenge especially for amelanotic melanoma in situ.

We report a case of amelanotic melanoma in situ mimicking an inflammatory lesion. The case is interesting from a clinical, histological and dermoscopy point of view.

Clinical case

A 70-year-old man presented with a 9-month history of a slowly growing and enlarging asymptomatic plaque on his leg. Clinical examination revealed an erythematous, scaly, not itchy, multifocal papule of 2 cm x 2.5 cm x 0.3 cm on the right pretibial area (Fig. 1).

Cross-polarized light epiluminescence dermoscopic examination revealed a disorganized pattern composed of scattered papules and plaques surmounted with polychromatic keratin scales (white, light brown and dark brown) underlayed by a pinkish background hue (Fig. 2).

Histopathologic examination of the excised lesion revealed a stratum corneum with basked wave hypercheratosis interrupted by irregular islands of hyper- and parakeratosis. The epidermis showed an acanthosis with irregular scattered melanocytes arranged in nests of different size and single cells at all levels of the epidermis. Single cells and nests also erupted into the stratum corneum (Fig. 3).

The basal stratum of the involved epidermis showed some vacuolization. The superficial dermis laying beneath revealed a dense lichenoid inflammatory infiltrate of lymphocytes with single plasma cells. There was focal fibrosis with extravasation of erythrocytes and increased number of capillaries. These findings were consistent with the diagnosis of melanoma in situ, Clark level I, under a lichen planus-like keratosis.

^{*} equal contributions

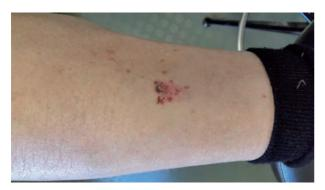

Figure 1. Clinical presentation as scattered hyperkeratotic papules and plaques of 2 x 2,5 x 0,5 cm on the right pretibial area

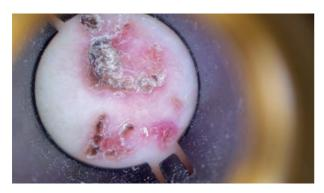

Figure 2. Cross-polarized light epiluminescence dermoscopic 10 x: disorganized pattern composed of scattered papules and plaques surmounted with polychromatic keratin scales (white, light brown and dark brown) underlayed by a pinkish background hue

Discussion

When considering MIS only, eight different dermoscopic subtypes have been proposed: reticular grey- blue, reticular, multicomponent, island, spitzoid, inverse network, net-blue globules, and globular. Of these, the reticular grey-blue is the most common. Amelanotic MIS presents as an erythematous macule or plaque and may initially be misdiagnosed as an inflammatory disorder. (1-3) The histopathologic diagnosis of melanoma in situ can be difficult and the use melanocytic markers like Melan-A, MITF, HMB45 helps to differentiate melanocytes from surrounding keratinocytes. (2) Excisional margins of 0.5 cm are considered the standard treatment for melanoma in situ (4,5). Clinical forms of amelanotic MIS pose a real challenge for the dermatologist. In our case, melanoma

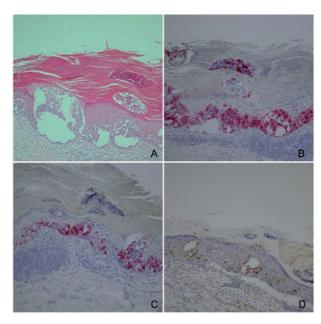

Figure 3. H&E 200x (A), HMB45 (B); Melan A (C); MITF (D). Immunohistochemistry results: HMB45 positive; Melan A positive; CAM5.2 negative; CK AE1/3 keratinocytes positive, melanocytes negative; EMA negative

in situ raised on non-sun-exposed skin, and probably induced a lichen planus-like keratosis as inflammatory reaction clinically masking the melanoma. With dermoscopy the only suspected signs were a pinkish background and the partially pigmented scales. No similar cases of "MIS with lichen planus-like keratosis as inflammatory reaction (LPLK)" could be found in Pub-Med. The herein described lesion showed a different dermoscopic and histologic appearance then seborrheic keratosis-like melanoma or other collisions form seborrheic keratosis and melanoma (6-10). We suspect that the lichen planus-like keratosis was indeed induced by the melanoma cells as inflammatory reaction, as melanoma cells lie perfect and olny within the reaction pattern and also because no keratotic lesion was noted in this area before melanoma insurgence.

References

- 1. Nikolaou V, Stratigos AJ. Emerging trends in the epidemiology of melanoma. Br J Dermatol 2014; 170: 11-9.
- 2. Ambrosini-Spaltro A, et al. Melanoma incidence and Breslow tumour thickness development in the central Alpine re-

498 A. Sisti, A. Fallaha, J. Tassinari, et al.

gion of South Tyrol from 1998 to 2012: a population-based study, J Eur Acad Dermatol Venereol 2015 Feb; 29(2): 243-8.

- 3. Higgins HW 2nd, et al. Melanoma in situ: Part I. Epidemiology, screening, and clinical features. J Am Acad Dermatol 2015; 73: 181-90, quiz 91-2.
- Higgins HW 2nd, et al. Melanoma in situ: Part II. Histopathology, treatment, and clinical management. J Am Acad Dermatol 2015 Aug; 73(2): 193-203; quiz 203-4
- Pflugfelder A, Kochs C, Blum A, et. al. Malignant melanoma S3-guideline "diagnosis, therapy and follow-up of melanoma". J Dtsch Dermatol Ges 2013 Aug; 11 Suppl 6: 1-116, 1-126
- 6. Salerni G, et. al. Seborrheic keratosis-like melanoma. J Am Acad Dermatol 2015 Jan; 72(1 Suppl): S53-5.
- Sisti A, Tassinari J, Milonia L, Grimaldi L, Nisi G. Limberg Flap for Surgical Treatment of Melanoma. Plast Reconstr Surg 2016 Sept; 138(3): 565e-6e.
- Sbano P, Nami N, Grimaldi L, Rubegni P. True amelanotic melanoma: the great masquerader. J Plast Reconstr Aesthet Surg 2010 Mar; 63(3): e307-8.

- 9. Sisti A, Sisti G, Oranges CM. Topical treatment of melanoma skin metastases with imiquimod: a review. Dermatol Online J 2014 Dec 12; 21(2).
- Catalano C, De Magnis A, Kanninen T, Sisti G, Sisti A, Sorbi F, Turrini I, Pimpinelli N, Fambrini M. Vulvar melanoma: a 33 years single Italian center experience. G. Ital Dermatol Venereol 2015 Jun; 150(3): 277-82.

Received: 23 August 2016
Accepted: 9 February 2017
Correspondence:
Andrea Sisti, MD
Division of Plastic and Reconstructive Surgery,
Department of Medicine, Surgery and Neuroscience
S. Maria alle Scotte Hospital,
University of Siena, Italy
Tel. 0577-585158
Fax 0577-585158
E-mail: asisti6@gmail.com